

Cas clinique

Patient de 69 ans.

Bilan IRM pour baisse visuelle non expliquée par l'examen ophtalmologique.

Avant de passer à la diapositive suivante, réfléchissez au protocole que vous demandez.

Cas clinique

T1



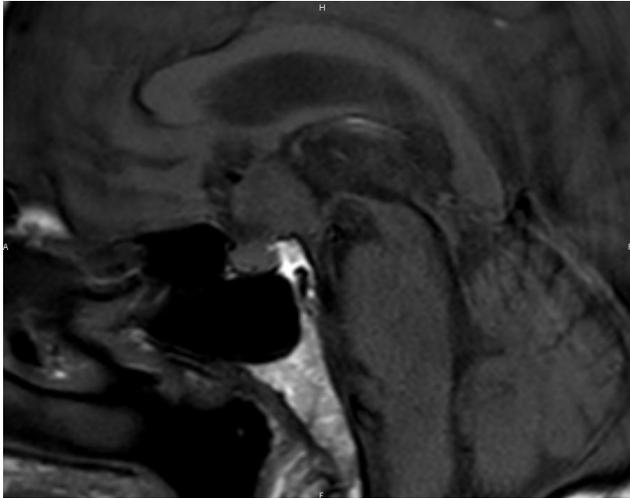

FLAIR

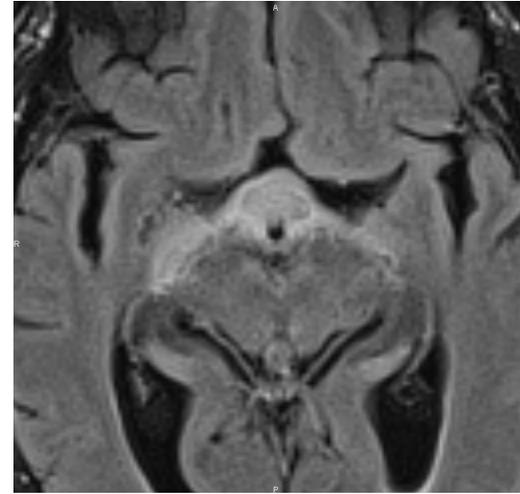

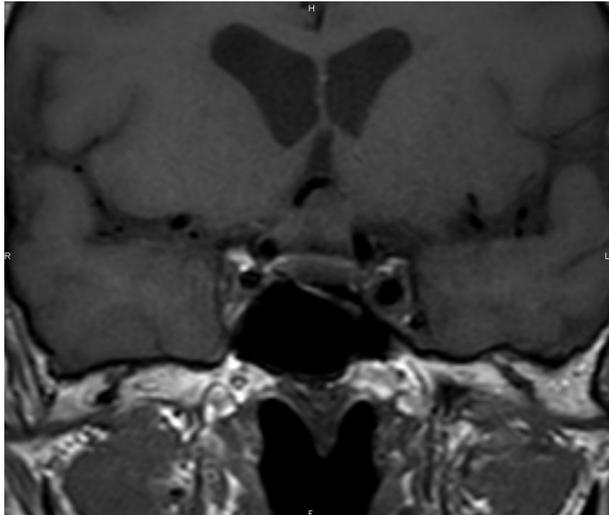

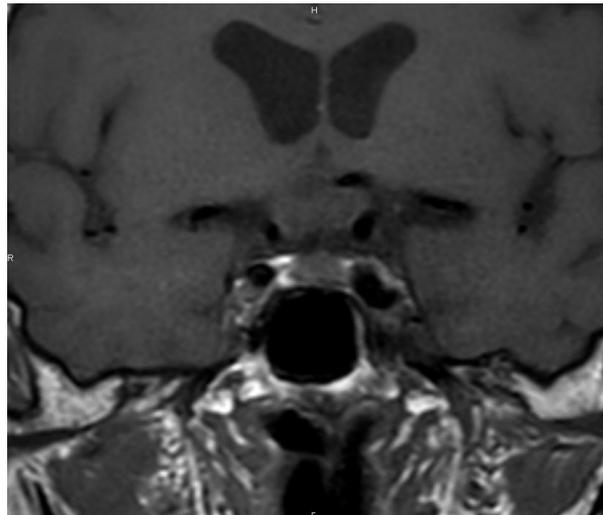

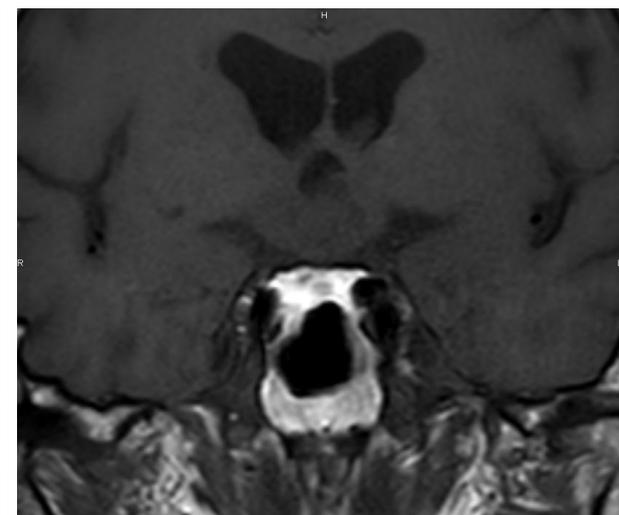

T1

Cas clinique



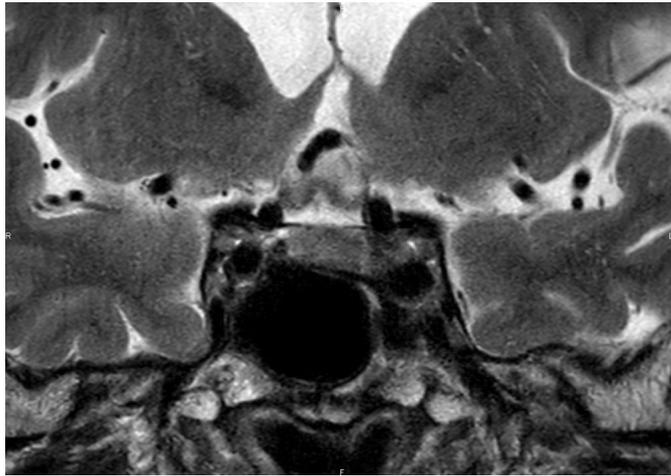

T2



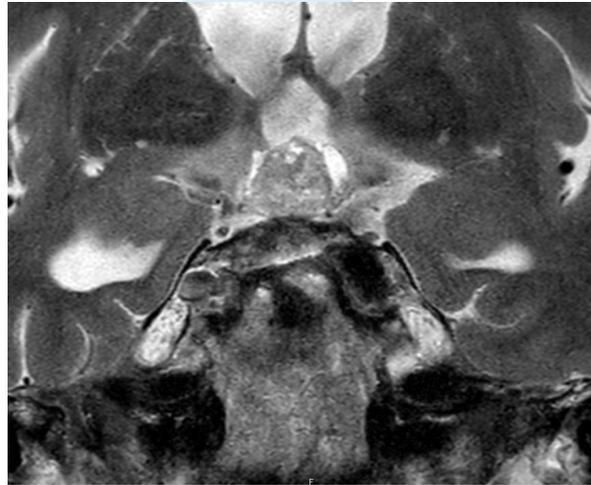

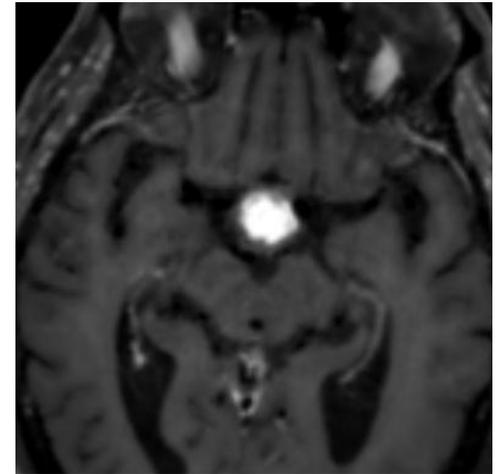

T1 injecté



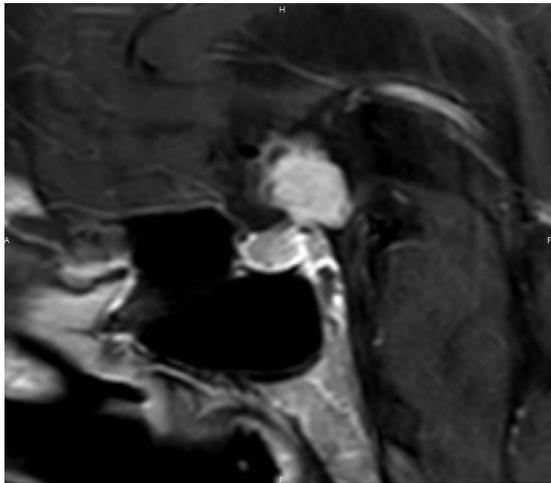

T1 injecté



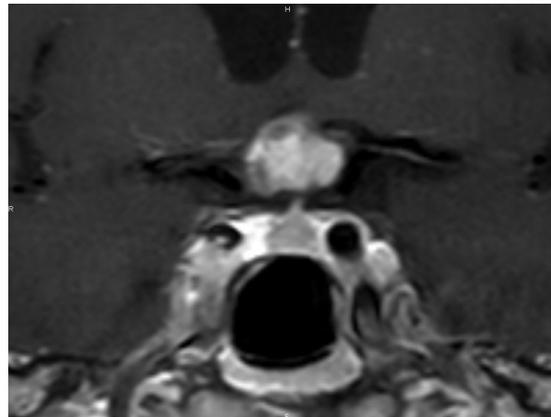

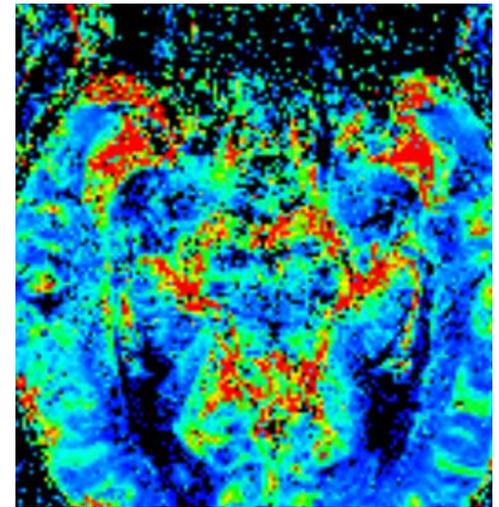

Perfusion T2

Siège de la lésion et diagnostic?